

Laparoscopy-assisted Transumbilical Removal of a Mesenteric Cyst in a Child

Emil Mammadov

Department of Pediatric Surgery, Near East University School of Medicine, Nicosia, Cyprus

Dear Editor,

Mesenteric cysts are rare intraabdominal benign tumors in children, the diagnosis of which is complicated by the absence of symptoms in majority of cases. Surgical removal is indicated to diminish the risk of bowel compression and intestinal obstruction (I-5). We present the case of a pediatric patient with a mesenteric cyst that was successfully managed with a laparoscopy-assisted technique.

A 3-year-old boy presented to the Emergency Department with complaints of recurrent abdominal pain and vomiting. Ultrasonographic examination revealed an abdominal cyst, measuring 8 cm, that displaced the ileal intestinal segments. The patient was preliminarily diagnosed with a mesenteric cyst/cystic lymphangioma, informed consent was taken and surgery was performed. A standard three-port laparoscopic technique that employed 5-mm trocars was performed. Laparoscopic exploration showed a cystic mass that originated from the ileal mesentery 70 cm proximal to the ileocecal valve. The mass compressed the neighboring intestinal segment from both sides. The cyst was aspirated for easier visualization and manipulation (Figure I). After aspiration, the mass was removed via an umbilical incision, and standard intestinal resection with end-to-end anastomosis was manually performed outside the abdomen (Figure 2, 3). The postoperative course was uneventful, and the patient was discharged on the fourth day after the surgery. Pathological examination results were consistent with a mesenteric cyst.

This case indicates the importance of diagnostic laparoscopy and laparoscopy-assisted management even in complex cases that require intestinal resection in children.

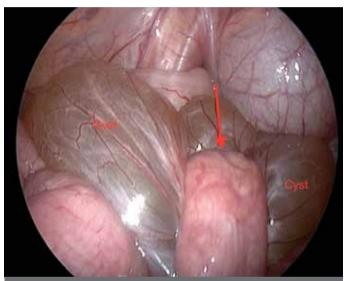

FIGURE I. Laparoscopic view of the cyst that compressed the ileum from both sides (red arrow)

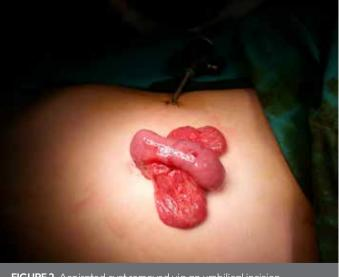

FIGURE 2. Aspirated cyst removed via an umbilical incision

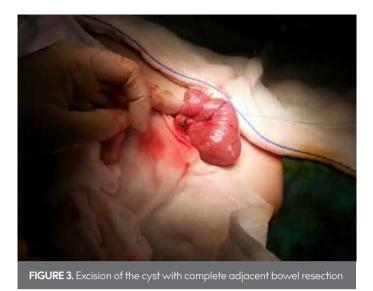

Ethics Committee Approval: N/A.

Informed Consent: Written informed consent was obtained from patient who participated in this study.

Peer-review: Externally peer-reviewed.

Conflict of Interest: No conflict of interest was declared by the authors.

Financial Disclosure: The authors declared that this study has received no financial support.

REFERENCES

- Trompetas V, Varsamidakis N. Laparoscopic management of mesenteric cysts. Surg Endosc 2003; 17: 2036. [CrossRef]
- Shamiyeh A, Rieger R, Schrenk P, Wayand W. Role of laparoscopic surgery in treatment of mesenteric cysts. Surg Endosc 1999; 13: 937-9. [CrossRef]
- Pampal A, Yagmurlu A. Successful laparoscopic removal of mesenteric and omental cysts in toddlers: 3 cases with a literature review.
 J Pediatr Surg 2012; 47: e5-8. [CrossRef]
- 4. Mason JE, Soper NJ, Brunt LM. Laparoscopic excision of mesenteric cysts: a report of two cases. Surg Laparosc Endosc Percutan Tech 2001; II: 382-4. [CrossRef]
- Asoglu O, Igci A, Karanlik H, Parlak M, Kecer M, Ozmen V, et al. Laparoscopic treatment of mesenteric cysts. Surg Endosc 2003; 17: 832.
 [CrossRef]