

Endobronchial Metastasis of Gastric Adenocarcinoma

Levent Özdemir¹, Burcu Özdemir², Yalcın Polat³

Department of Chest Disease, Dörtyol State Hospital, Hatay, Turkey

Department of Chest Disease, İskenderun State Hospital, Hatay, Turkey

Department of Pathology, Maltepe University School of Medicine, İstanbul, Turkey

Dear Editor,

Endobronchial metastasis is rarely seen during the course of extrapulmonary malignant disease. Endobronchial metastases are frequently seen in breast, colon, and renal adenocarcinomas. They are less frequently seen in bladder, skin, thyroid, and pancreatic tumors; ovarian, testicular, and uterine melanomas; and various sarcomas. Pulmonary involvement of stomach cancer is commonly seen as lymphangitis carcinomatosis, pleural effusion, and solitary pulmonary nodule. Its endobronchial metastasis is rarely seen (1).

A 4I-year-old male patient presented with complaints of cough, shortness of breath, and wheezing. In anamnesis, he had an operation and received treatments of chemotherapy and radiotherapy 2 years earlier due to gastric adenocarcinoma. In tomography, a nodular formation of 2 cm that extended from the left lower lobe superior to the basal segment was detected in the patient (Figure I, 2). In bronchoscopy, mucosal irregularity and hyperemia existed at the entrance superiyor of the left lower lobe. In immunohistochemical staining of a mucosal biopsy, tumor cells stained positive for carcinoembryonic antigen (CEA) and cytoceratin 7 (CK7) and no staining with tyroid transcription foctor-I (TTFI), cluster of diferantiation 20 (CD20), caudal-type homeobox 2 (CDX2), or NAPSIN A was detected. Our case was evaluated in keeping with adenocarcinoma metastasis in light of the morphology, clinical history, and immunohistochemical staining (Figure 3).

Ethics Committee Approval: N/A

Informed Consent: N/A

Peer-review: Externally peer-reviewed.

Author contributions: Concept - L.Ö., B.Ö., Y.P.; Design - L.Ö., B.Ö., Y.P.; Supervision - L.Ö.; Resource - L.Ö.; Materials - L.Ö.; Data Collection and/or Processing - L.Ö.; Analysis and/or Interpretation - L.Ö.; Literature Search - L.Ö.; Writing - L.Ö.; Critical Reviews - L.Ö., B.Ö.

Conflict of Interest: No conflict of interest was declared by the authors.

Financial Disclosure: The authors declared that this study has received no financial support.

REFERENCES

I. Hanyu T, Kanda T, Matsuki A, Hasegawa G, Yajima K, Tsuchida M et al. Endobronchial metastasis from adenocarcinoma of gastric cardia 7 years after potentially curable resection. World J Gastrointest Surg 2010; 2: 270–4. [CrossRef]

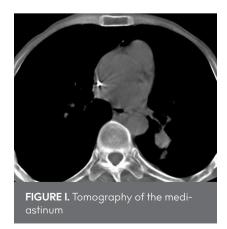

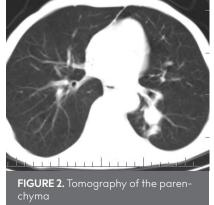

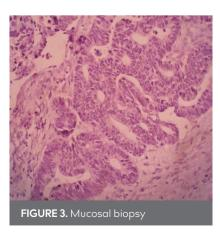

This study was presented at the Thoracic Society 17th Annual Conference, 2-6 April 2014, Antalya, Turkey